Systematic approach to sonographic evaluation of the pelvis in women with suspected endometriosis, including terms, definitions and measurements

A consensus opinion from the International Deep Endometriosis Analysis (IDEA) group

Ultrasound Obstet Gynecol 2016;48:318-32.

A. Anterior Compartment



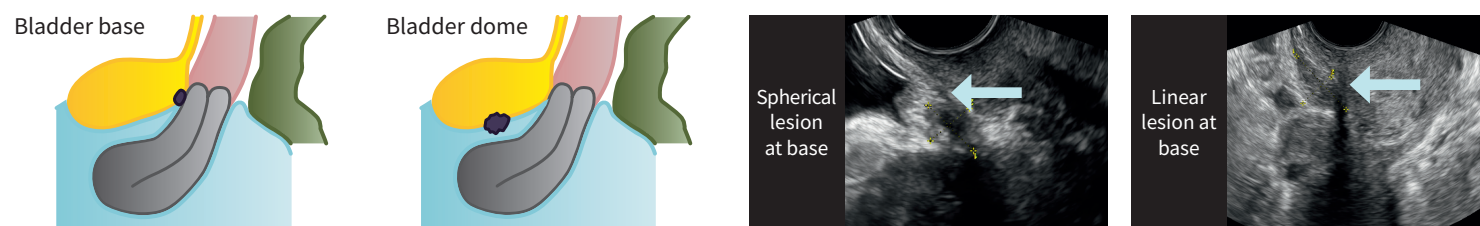

B. Posterior Compartment



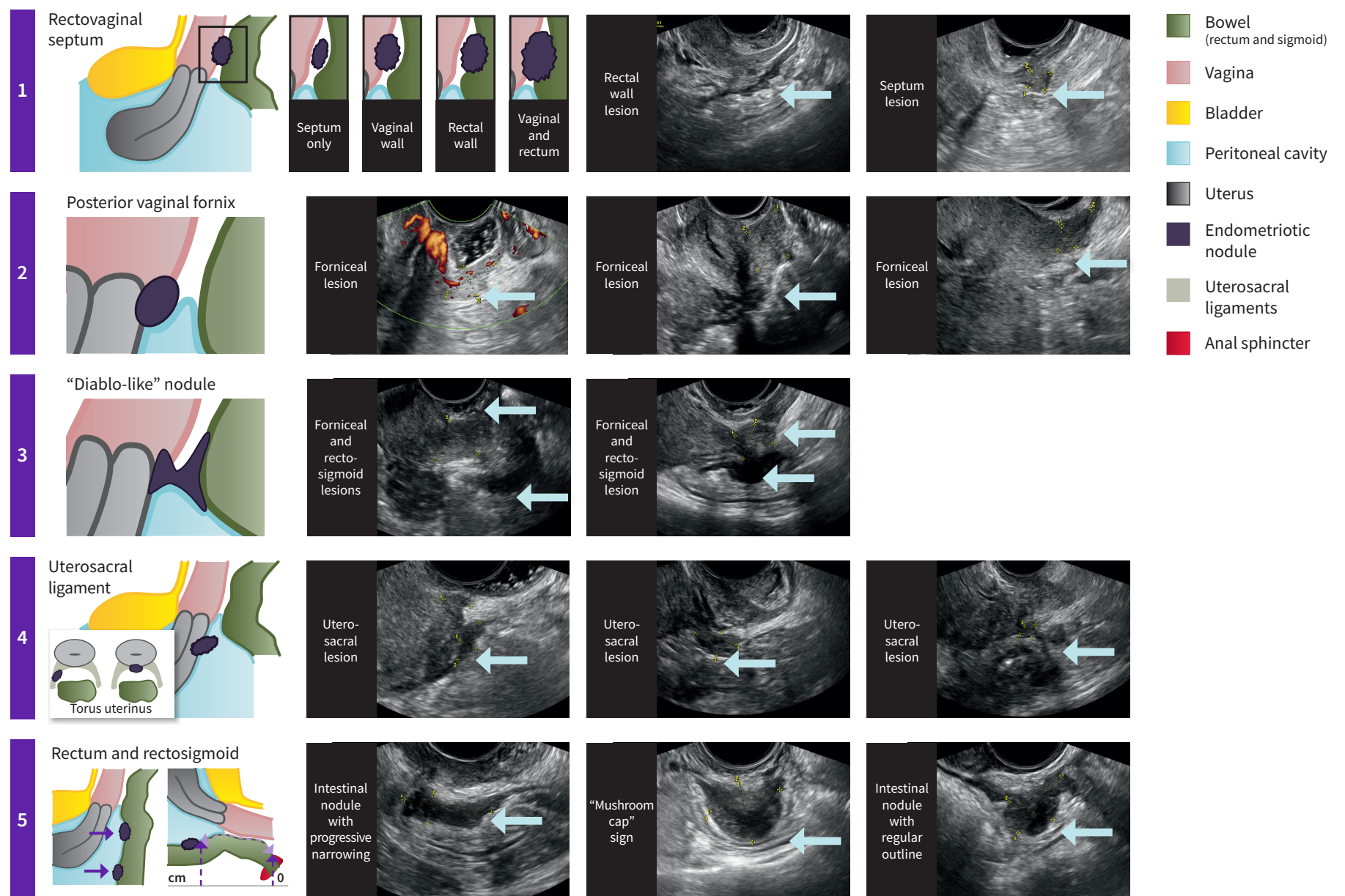

Dynamic ultrasonography

First step: Routine evaluation of uterus and adnexa (+ sonographic signs of adenomyosis/presence or absence of endometrioma)

Second step: Evaluation of transvaginal sonographic "soft markers" (i.e. site-specific tenderness and ovarian mobility)

Third step: Assessment of status of POD using real-time ultrasound-based "sliding sign"

Fourth step: Assessment for DIE nodules in anterior and posterior compartments

Products mentioned in the material may be subject to government regulations and may not be available in all countries. Shipment and effective sale can only occur after approval from the regulator. Please check with local GE HealthCare representative for details.

© 2024 GE HealthCare.

GE is a trademark of General Electric Company used under trademark license.

March 2024
JB28112XX